



Doctor's Copy

PennHIP Report

Referring Veterinarian: Dr Timothy Lassett

Clinic Name: North Bay Animal and Bird Hospital

Email: northbayanimal@tampabayvets.net

Clinic Address: 9801 West Hillsborough Avenue

Tampa, FL 33615

Phone: (813) 885-4477

Fax: (813) 885-7540

Patient Information

Client: KIRKPATRICK, JENNIPHER

Tattoo Num:

Patient Name: MAGNOLIA

Patient ID: NB36292

Reg. Name:

Registration Num:

PennHIP Num: 174532

Microchip Num:

Species: Canine

Breed: GOLDEN RETRIEVER

Date of Birth: 04 Jan 2021

Age: 17 months

Sex: Female

Weight: 77 lbs/34.9 kgs

Date of Study: 03 Jun 2022

Date Submitted: 03 Jun 2022

Date of Report: 09 Jun 2022

Findings

Distraction Index (DI): Right DI = 0.33, Left DI = 0.39.

Osteoarthritis (OA): No radiographic evidence of OA for either hip.

Cavitation/Other Findings: No cavitation present.

Interpretation

Distraction Index (DI): The laxity ranking is based on the hip with the greater laxity (larger DI). In this case the DI used is 0.39.

OA Risk Category: The DI is between 0.31 and 0.49. This patient is at mild risk for hip OA.

Distraction Index Chart:

GOLDEN RETRIEVER

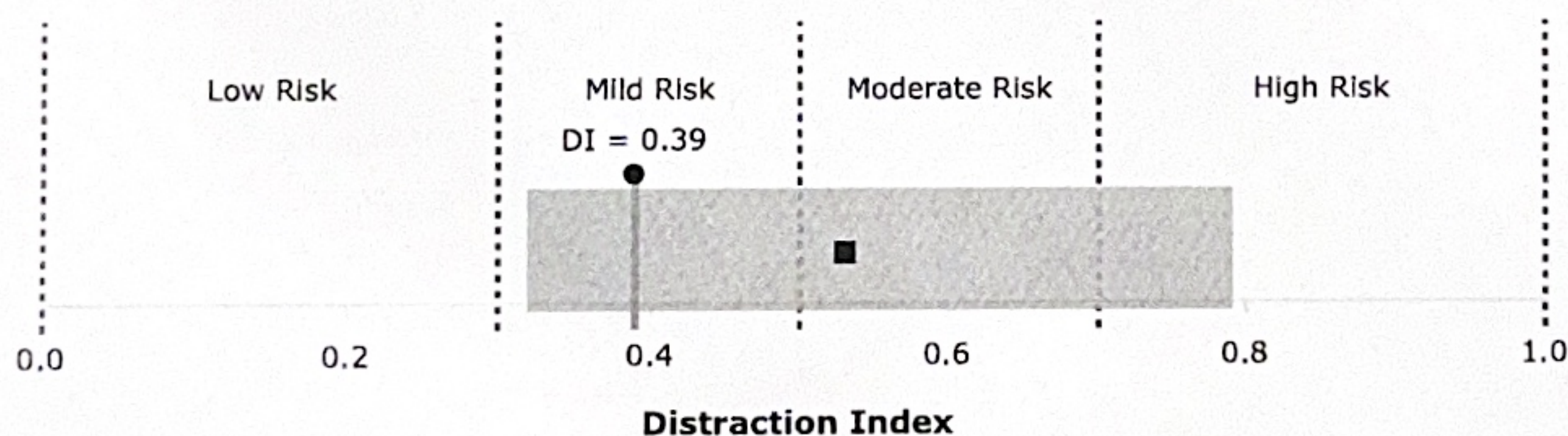

BREED STATISTICS: This interpretation is based on a cross-section of 24215 canine patients of the GOLDEN RETRIEVER breed in the AIS PennHIP database. The gray strip represents the central 90% range of DIs (0.32 - 0.79) for the breed. The breed average DI is 0.53 (solid square). The patient DI is the solid circle (0.39).